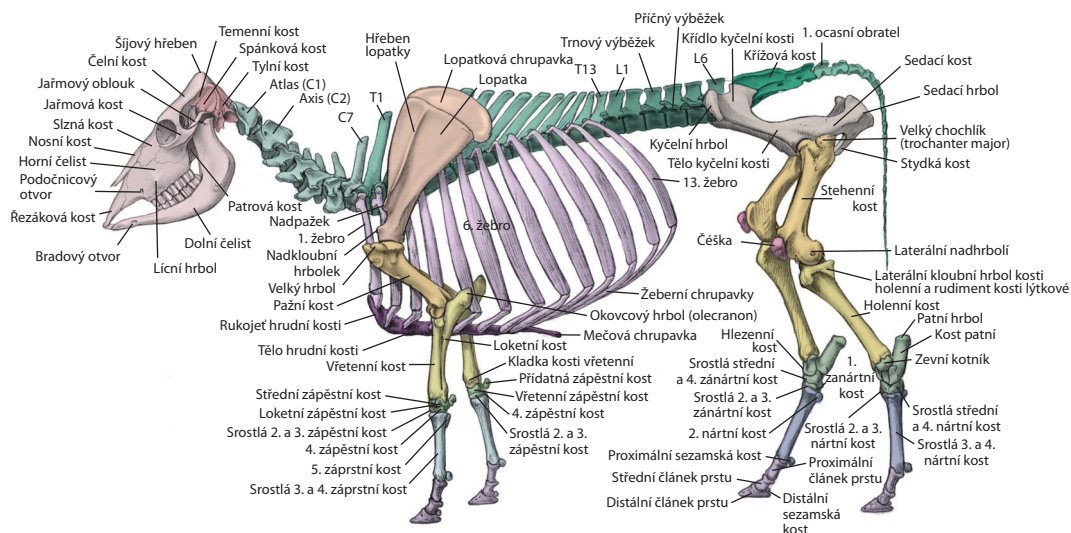
OBRÁZEK 7-2 Kostra skotu. (Převzato a upraveno z McCracken TO, Kainer RA, Spurgeon TL. Spurgeon's Color Atlas of Large Animal Anatomy: The Essentials. Baltimore, MD: Lippincott Williams & Wilkins, 1999.)



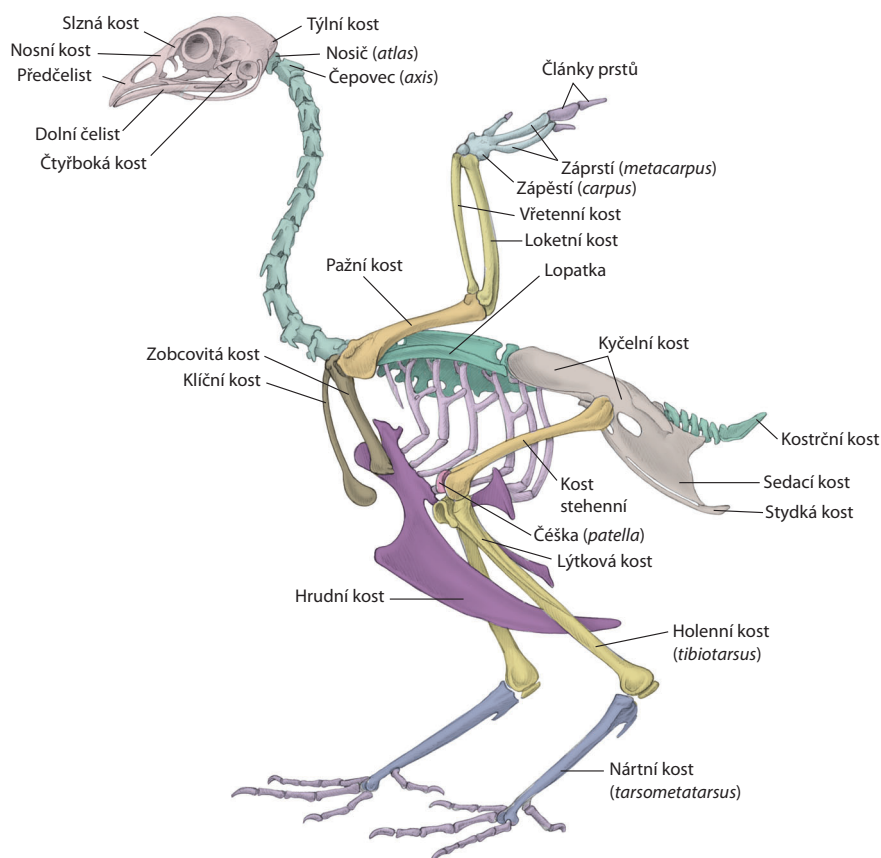

OBRÁZEK 7-3 Kostra kuřete. (Převzato a upraveno z McCracken TO, Kainer RA, Spurgeon TL. Spurgeon's Color Atlas of Large Animal Anatomy: The Essentials. Baltimore, MD: Lippincott Williams & Wilkins, 1999.)